## case report

# Chronic nonischemic ileo-ileo-colic intussusception

## Goran Roic<sup>1</sup>, Zvonimir Vrtar<sup>2</sup>, Vesna Posaric<sup>1</sup>, Igor Boric<sup>1</sup>, Irenej Cigit<sup>2</sup>

<sup>1</sup>Department of Pediatric Radiology, <sup>2</sup>Department of Pediatric Surgery, Children's Hospital Zagreb, Zagreb, Croatia

**Background.** Chronic intussusception is a prolapse of a portion of the bowel into the lumen of an immediately adjacent segment of the bowel; it lasts for 14 days or more. The aim of the article is to present a rare cause of nonacute abdominal pain.

Case report. We report about 14-year-old girl who presented with a one-month history of intermittent cramping lower abdominal pain and change in bowel behavior. Plain abdominal x-ray, ultrasonography and CT were performed. Laparatomy revealed an ileo-ileo-colic intusussception (70 cm long); invaginated Meckel's diverticulum was a prevailing anomaly.

**Conclusions.** Atypical clinical presentation of chronic intussusception often results in delayed or inadequate management of such cases because of the lack of suspicion of a correct diagnosis. Preoperative diagnosis of invagination was based on ultrasonography and computed tomography (CT) which proved again as the most effective and useful preoperative diagnostic method. Surgical intervention is always needed in adults and older children because of high incidence of underlying lesions in them.

Keywords: ileal diseases; intussusception; Meckel's diverticulum

#### Introduction

Intussusception (invagination) is a prolapse of a portion of the bowel into the lumen of an immediately adjacent segment of the bowel. The acute type does not present as great a diagnostic problem as does the chronic intussusception. The chronic intussusception is

Received 9 July 2004 Accepted 15 August 2004

Correspondence to: Goran Roić, M.D., Department of Pediatric Radiology, Department of Pediatric Surgery, Children,s Hospital Zagreb, Klaićeva 16, 10 000 Zagreb, Croatia; Phone: +385 1 4600231; Fax: +385 1 4600228; E-mail: goran.roic@zg.htnet.hr defined as intus susception lasting for 14 days or more.  $^{1}$ 

Adult intussusception is the cause of 1-5% of all bowel obstructions.<sup>2</sup> A vast majority (95%) of intussusceptions occurs in children, whereas only 5% occur in adults.<sup>3</sup>

In adults, 80%–90% of cases have a demonstrable cause. Approximately 65% are due to a neoplasm, whereas nonneoplastic causes compose the remaining 15%–25% of cases with a known cause and include adhesions and postoperative complications, Meckel's diverticulum, lymphoid hyperplasia and adenitis, trauma, celiac disease, duplications, and Henoch-Schönlein purpura.<sup>4</sup> Treatment always requires surgical excision.<sup>5</sup>

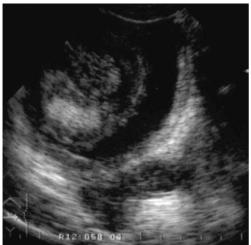

**Figure 1a.** Intussusception. Transverse sonogram through the lower abdomen demonstrates a rounded mass; peritoneal fluid is trapped between the serosal layers.

### Case report

A 14-year-old girl presented with a onemonth history of intermittent cramping lower abdominal pain and change in bowel behavior. Due to menstrual problems, the patient was initially treated as dysmenorrhea.

Abdominal ultrasonography revealed a soft-tissue mass with hypoechoic outer layer and central echogenic area; the peristalsis through invaginated ileum was active (Figure 1a). The characteristic US findings in a longitudinal plane were alternating hypoechoic and echogenic layers called the »sandwich« or »pseudokidney« sign (Figure 2b). Plain ab-

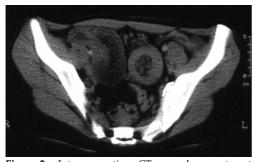

**Figure 2a.** Intussusception. CT scan shows a target sign in the region of the terminal ileum.

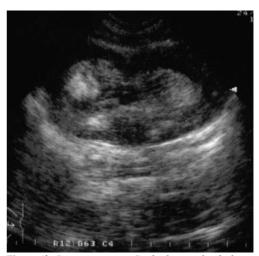

Figure 1b. Intussusception. In the longitudinal plane, the alternating hypoechoic and echogenic layers are called »sandwich« or »pseudokidney sign«.

dominal x-ray showed slightly dilated loops of the small bowel without air-fluid levels.

CT of the abdomen showed concentric rings (\*\*target\*\* sign) with the thickening of the affected bowel and intraluminal areas of fat attenuation due to mesentery and Meckel's diverticulum drawn into the intussusception (Figures 2a, 2b).

Laparatomy revealed an ileo-ileo-colic intusussception (70 cm long); the prevailing anomaly was invaginated Meckel's diverticulum.

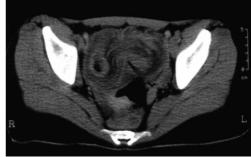

**Figure 2b.** Intussusception. CT scan obtained caudad to Figure 2A shows the presence of fat in the center of ileal intraluminal mass specific for inverted Meckel's diverticulum.

### Discussion

The classical presentation of intussusception consisting of pathognomonic triad of severe abdominal pain, bloody stool, and a palpable abdominal mass leads to the correct diagnosis in the majority of the patients. Intussusception can also be present in a subacute or chronic form with a long history of less severe symptoms. <sup>1,6</sup> This form of *»nonischemic«* intussusception is a distinct entity with atypical clinical presentation and often results in delayed diagnosis due to low index of suspicion. <sup>6</sup>

If one considers the possibility, chronic intussusception can be readily diagnosed by sonography; the CT appearances are pathognomonic. The CT appearances are pathognomonic. Ultrasonography of transverse sections shows a mass with a swirled appearance of sonolucent and hyperechoic bowel wall of the loop-within-a-loop. The characteristic US findings in a plane transverse to intussusception are a sandwichlike or pseudokidney appearance of the intussuscipiens and the intussusceptum with a hypoechoic ring surrounding an echogenic center; it appears as if multiple layers would build the walls of the intussuscepted bowel loops.

Typical CT findings of intussusception are thickening of the affected bowel segment, areas of fat attenuation within the abnormal bowel loop, concentric rings (\*\*\*target\*\* sign\*\*), and an intraluminal soft-tissue mass at the leading end of the intussusceptum. 10,11 The \*\*\*target\*\* appearance is not specific for intussusception, and it may also be seen in neutropenic colitis and cystic fibrosis. 12 With intussusception, the mesentery invaginates the bowel and is trapped between the overlying layers of the bowel in the intussusceptum and intussuscipiens. In our case, CT and ultrasonography findings were typical.

Intussusception in adults must be managed by surgery, and intestinal resection is the procedure of choice.<sup>13</sup> The laparoscopic approach offers both a diagnostic and thera-

peutic option. Laparoscopy may be used as the final diagnostic or/and therapeutic tool for intussusception in adults.<sup>2</sup>

Chronic intestinal invagination is a rare cause of nonacute adult abdominal pain and Meckel's divertculum is a rare, though prevailing cause of intestinal invagination. Atypical clinical presentation of chronic intussusception often results in delayed or inadequate management of such cases because of the lack of suspicion of a correct diagnosis. Preoperative diagnosis of invagination was based on ultrasonography and computed tomography which proved again as the most effective and useful preoperative diagnostic methods. Surgical intervention is always needed in adults and older children because of high incidence of underlying lesions in them.

#### References

- Chang ML, Cheung W, Ling YK, Chiu WW. Chronic intussusception in children: report of one case. Zhongua Min Guo Xiao Er Ke Yi Xue Hui Za Zhi 1994; 35(4): 335-40.
- Alonso V. Targarona EM, Bendahan GE, Kobus C, Moya I, Cherichetti C, et al. Laparoscopic treatment for intussusception of the small intestine in the adult. Surg Laparosc Endosc Pct Tech 2003; 13: 394-6.
- 3. Kuestermann SA, Saleeb SF, Teplick SK. General case of the day. *Radiographics* 1999; **19**: 539-41.
- 4. Felix EL, Cohen MH, Bernstein AD, Schwartz JH. Adult intussusception: case report of recurrent intussusception and review of the literature. *Am J Surg* 1976; **131:** 758-61.
- Azar T, Berger DL. Adult intussusception. Ann Surg 1997; 226: 134-8.
- Shekhawat NS, Prabhakar G, Sinha DD, Goyal RB, Gupta A, Sharma RK, et al. Nonischemic intussusception in childhood. *J Pediatr Surg* 1992; 27: 1433-5.
- Baracchini A, Chiaravalloti G, Quinti S, Rosi A, Favili T, Ughi C, et al. Intestinal intussusception in children. *Minerva Pediatr* 1995; 47: 215-9.

- Sachs M, Encke A. Entero-enteral invagination of the small intestine in adults. A rare cause of »uncertain abdomen«. *Langenbecks Arch Chir* 1993; 378(5): 288-91.
- 9. Kurtz B, Steidle B, Molzahn E. Invagination in adults. Rofo Forschr Geb Rontgenstr Neuen Bildgeg Verfahr 1993; 58: 314-9.
- 10. Lorigan JG, Dubrow RA. The computed tomographic appearances and clinical significance of intussusception in adults with malignant neoplasms. *Br J Radiol* 1990; **63**: 257-62.
- Gayer G, Apter S, Hofmann C, Nass S, Amitai M, Zissin R, et al. Intussusception in adults: CT diagnosis. Clin Radiol 1998; 53: 53-7.
- 12. Merine D, Fishman E, Jonesa B. CT of the small bowel and mesentery. *Radiol Clin North Am* 1989; 27: 707-15.
- 13. Martin-Lorenzo JG, Torralba-Martinez A, Liron-Ruiz R, Flores-Pastor B, Miguel-Perello J, Aguilar-Jimenez J, et al. Intestinal invagination in adults: preoperative diagnosis and management. *Int J Colorectal Dis* 2004; **19:** 68-72.